CODEN (USA): IJPB07

ISSN: 2320-9267

Indian Journal of Pharmaceutical and Biological Research (IJPBR) Journal homepage: www.ijpbr.in

Research Article

DOI: https://doi.org/10.30750/ijpbr.6.4.2

Histological investigation of the effect of A-Tocopherol on Arterial Wall Structure in Diabetic Rat Model Leyla Bahar¹*, Mehmet Gül²

¹Mersin University, Vocational School of Health Service, Mersin, Turkey. ² İnönü University Faculty of Medicine, Department of Histology and Embryology, Malatya, Turkey.

ARTICLE INFO:	Abstract		
Article history: Received: 15 September 2018 Received in revised form: 15 November 2018 Accepted: 20 November 2018 Available online: 31 December 2018	Cardiovascular diseases are the most important cause of mortality in diabetic individuals. The aim of our study is to investigate histologically whether the use of alpha-tocopherol in diabetic rats would have an effect on the antioxidant system and would provide positive effects on vessel wall damage. For the study, 32 wistar Albino rats were randomly divided into 4 groups. The groups are Control+SF, Control+alpha-tocopherol, DM model, DM+alpha-tocopherol. Arterial tissue specimens were fixed formaldehyde. Routine tissue follow-up was		
<i>Keywords:</i> Alpha-tocopherol, Cardiovascular system, Diabetes mellitus, Vascular injury.	performed and hematoxylin-Eosin (H-E) staining was performed. Arterial wall damage score was calculated. As a result of the evaluation, Kruskal-Wallis, Mann-Whitney U Test and descriptive analyzes were applied for statistical analyzes. In light microscopic examinations; in DM group was determined endothelial cell damage, intracytoplasmic edema and swelling in the smooth muscle cells. In sections of the DM + alpha-tocopherol group, endothelial cells were evaluated as normal. Although there were no differences between DM and DM + alpha-tocopherol groups, there was a significant difference in luminal diameter between Control and DM +alpha-tocopherol in evaluating parameters such as vessel diameter, lumen cap, vessel wall thickness and Tunica media thickness ($p < 0,005$). In our study, the use of alpha-tocopherol in diabetic rats was thought to have an effect on the antioxidant system, which could have a positive effect on vessel wall injury. However, it has come to the conclusion that the therapeutic effect of alpha-tocopherol on cellular damage due to vascular complications in the vascular structure of diabetes is limited.		

Introduction

Diabetes mellitus (DM) is a metabolic disease of carbohydrates, lipids and proteins, defined by the high levels of fasting and postprandial plasma glucose. The prevalence of diabetes in the world has been increasing dramatically [1]. Hyperlipidemia, inflammation and altered antioxidant profiles are expected complications for diabetes mellitus [2]. Cardiovascular diseases are the most important cause of mortality in diabetic patients [3,4]. Cardiovascular complications are mortality reasons 2-5 times more often in diabetic patients in comparison with nondiabetic patients having the similar ages and the same gender. And this is due to the imbalance between reactive oxygen species (ROS) and anti-oxidant systems [5]. If free radical production exceeds the capacity of antioxidant defense, oxidative stress occurs and results in cellular damage. The role of antioxidants in the fight against oxidative stress was found to be important. [6]. The protective effects of antioxidants were presented by experimental, clinical and epidemiological studies and it was thought that antioxidants may be helpful in the treatment of diabetes and its complications. Many studies have been conducted on the use of antioxidants in experimental diabetes models [7]. Antioxidants reduce oxidative stress, reduce peripheral nerve and vascular disorders [8]. Alpha-tocopherol (vitamin E) is a fat-soluble essential vitamin that acts as an antioxidant in the human body, which also benefits in improving diabetic complications on various tissues.[9,10].

Reactive oxygen species due to oxidative stress have been shown to cause ineffective erythropoiesis and increased lysis of erythrocytes in some experimental animals and humans. Several studies on patients with various hereditary hemolytic anemia, chronic kidney disease, early low birth weight infants and apparently healthy people have shown that vitamin E can be therapeutically effective in the prevention and / or treatment of anemia in these subjects. [11]. In this study, the histological evaluation of alpha-tocopherol, which has beneficial effects on the cardiovascular system, on the aortic wall of diabetic rats was evaluated. The aim of our study; The aim of this study was to histologically investigate whether the

*Corresponding Author: Leyla Bahar, Vocational School of Health Service, Mersin University, Mersin, Turkey. E-Mail: leylabahar@mersin.edu.tr 5 use of alpha-tocopherol in diabetic rats has positive effects on vascular wall damage by acting on the antioxidant system.

Materials and Methods

This study was conducted at Mersin University, School of Medicine, Experimental Animals Research Laboratory (Mersin, Turkey). For animal experiments, approval was obtained from Mersin University Animal Experiments Ethics Committee. Thirty-two Wistar Albino rats were randomly divided into four groups. For the formation of a DM model in half of the experimental groups; streptozotocin (STZ) solution in freshly prepared pH 4.5 citrate buffer was administered to Wistar male rats as a single dose of 40 mg / kg intraperitoneally (i.p). Blood glucose was measured by glucometer (Aquo-Check, Roche) at 48 and 72 hours after the application. For rats forming the diabetes group; those with a blood sugar level above 300 mg / dl on average were considered DM. For antioxidant application; A daily dose of 40 mg / kg (i.p) Alpha-tocopherol was given for 3 weeks. At the end of the experiment, rats were excised under anesthesia, and arterial tissues were removed and histological evaluation was started.

Experimental groups: Control + SF, Control+alphatocopherol, DM model, DM + alpha-tocopherol. Hematoxylin-Eosin stained arterial cross-sections were measured in each of the widest and narrowest two axes by measuring arterial diameters and artery lumen diameters. In addition, arterial wall thickness and media thickness were measured at two different points and mean arterial wall thickness and mean media layer thickness were calculated: Vascular diameter, lumen cap, vessel wall thickness, Tunica media thickness were measured and comparisons were made between the groups.

Histological Tissue follow-up Stages: Arterial tissue samples were fixed for 48 hours with 10% neutral phosphate buffered formaldehyde. Tissue samples were passed through ethanol series (50-99 %) and dehydrated. Transparency was performed by passing through xylene series and infiltration was completed by passing through melted paraffins (62 °C), then it was embedded in paraffin blocks with luminal surfaces. 6 µm thick sections were taken on the slides with a microtome from the paraffin blocks. Hematoxylin eosin (H-E) staining was applied to the sections after deparaffinization and rehydration procedures. All sections were examined by Nikon Eclipse Ni-U light microscope with Nikon NIS-Elements Documentation 4.5 image analysis system, measurements were made and micrographs were taken with the Nikon DS-Fi2 camera (Nikon Corporation, Tokyo, Japan). Hematoxylin-Eosin stained artery cross-sections were measured at the widest and narrowest two axes, and arterial diameter and arterial lumen diameters were measured, and mean arterial diameters and

lumen diameters were calculated. In addition, by measuring the thickness of the arterial wall thickness and media layer from two different points; mean arterial wall thickness and mean media layer thickness were calculated. Endothelial damage, smooth muscle cell damage and elastic lamina damage were scored in these sections (no = 0, focal areas-mild = 1, moderate-to-severe = 2, widespread-severe = 3, maximum total score = 9.

Statistical Analysis

Descriptive analyzes were used for statistical analysis, Kruskal-Wallis test was used to test the significance of the differences between the averages of the groups and Mann-Whitney U Test was used to compare the independent data.

Results

When light microscopic examinations of arterial tissue of Control+SF group were performed; the endothelial cells were sturdy and intact, overall, with H + E-stained artery crosssections. The tunica intima, Tunica media and Tunica adventisia layers of the aortic vein were observed in normal histological structure. At the same time, no pathology was observed in the endothelial and subendothelial layer. The alignment of muscle cells and the morphology of elastic laminae were normal (Fig.1A). Control + Alpha Tocopherol group: Hematoxylin-Eosin-stained arterial sections. endothelial cells, smooth muscle cells and elastic laminae were evaluated in normal structure (Fig. 1B). In the arterial sections of the DM group; In some areas, endothelial cell damage, intracytoplasmic edema and swelling in smooth muscle cells, deformation in elastic laminae and separation of fibers were determined. A decrease in smooth muscle cell nuclei was observed in the aortic group in tunica media (Fig. 1C). DM + alpha-tocopherol group: Hematoxylin-Eosinstained arterial sections were evaluated for normal endothelial cells. In some of the media laver smooth muscle cells, small transparent areas were evaluated perinuclear as intracytoplasmic edema. Intracytoplasmic edema and swelling in smooth muscle cells rarely detected (Fig. 1D). At the same time, in Table 1; the group's definition statistics are seen.

Statistical Analysis

For statistical analysis, Kruskal-Wallis, Mann-Whitney Test and descriptive analyzes were performed (Table 1). As a result of the evaluation of the parameters related to the vascular structure: vessel diameter, lumen cap, vessel wall thickness, Tunica media thickness: DM and DM+ alpha-tocopherol groups were not observed any difference (p> 0.05). There was a significant difference between the Control and DM +alphatocopherol groups in terms of vessel diameter and lumen diameter (p<0.05).

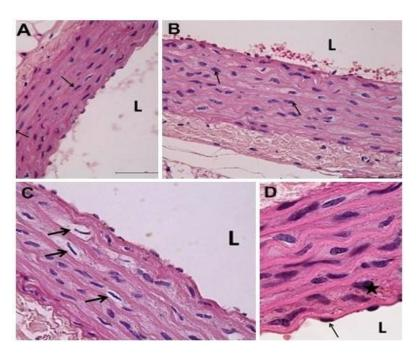

Fig.1: Fig.1A-Control +SF group, Fig.1B-Control+Alpha-tocopherol. Fig.1C-DM group; Fig.1D; DM+ Alpha-tocopherol. Arterial lumen (L), artery media layer, smooth muscle cell nuclei (thin arrow) intrastoplasmic edema and swelling (thick arrow), intima ve media tabasında lipofuscin granülleri (yıldız). H&E, Scale bar = 100 µm

Manuel Children Marker Contraction (Contraction Contraction)					
Mean± Std.	Ν	VESSEL	LUMEN	VESSEL	T. MEDIA
Deviation		DİAMATER	DİAMATER	WALL	THICKNESS
				THICKNESS	
	8	1181,8217±	991,9225±	89,7008±	64,2592±
CONTROL		81,80941	66,42591	14,39775	9,63392
CONTROL+A	8	993,2658±	822,4150±	101,4183±	76,1967±
TOCOPHEROL		128,51002	170,47577	24,53467	22,57690
DIABETES	8	1011,0600±	893,2125±	86,7575±	63,6692±
MELLİTUS		57,14975	32,09107	22,41240	10,39268
DIABETES	8	1003,3871±	852,0893±	$78,0050\pm$	62,9693±
MELLİTUS +A		87,54695	52,51561	11,62636	9,18370
TOCOPHEROL					

 Tab.1: Descriptive Statistics of Groups (Mean± Std. Deviation)

Discussion

DM is a disease with long-term microvascular and macrovascular complications. Data from clinical and experimental studies indicate that DM is an important factor predisposing to atherosclerotic diseases and especially Coronary Heart Disease (CHD). In DM, the incidence of cardiovascular disease is higher in both sexes and all ages. Atherosclerotic complications such as coronary artery disease, peripheral vascular disease and cerebrovascular disease are the most common causes of morbidity and mortality in diabetic patients. [12]. Recent evidence suggests that hyperglycemia may be effective in the early stages of vascular cells, that it promotes the development of vascular complications in the future, and that this effect is mediated by oxidative stress. Evidence suggests that this "memory" can occur even when a

good glycemia control is achieved. This phenomenon was called the metabolic memory and it has been suggested that glucose release may be very harmful to the vascular structure. This evidence raises many questions about the management of diabetes in patients with diabetes. In particular, the presence of metabolic memory necessitates early and aggressive treatment of hyperglycemia. Long-term follow-ups show that; A more challenging therapeutic strategy may be necessary to maintain glycemia in a normal-narrow range. Some evidence has suggested that several different aspects of hyperglycemia may contribute to the development of diabetic complications more than HbA1c levels. [13,14]. Endotelyum is a large organ that plays a role in the development of cardiovascular disease in diabetic people. [15]. Therefore, how these different aspects of the vessel wall of hyperglycemia affect and contribute to cardiovascular risk in diabetes attracts considerable attention.

14. Bahçeci et al. reported that DM causes angiopathic changes in a very important vessel such as the aorta even in the very early period. [16]. The possible sources of oxidative stress in diabetes are the autooxidation of glucose, diminishing tissue concentrations of antioxidants such as reduced glutathione and alpha-tocopherol, and poor activity of antioxidant defense enzymes. [17,18]. Özkan et al. also investigated the effect of triple antioxidant (alpha-tocopherol, C vit., Alpha lipoic acid) on the brains of diabetic rats. Antioxidants prevent lipid peroxidation and reduction of endonural blood flow in the cell membrane by reducing oxidative stress. In this way, they reduce peripheral nerve and vascular disorders. [8]. Paolisso et al. Type 2 diabetes patients taking alpha-tocopherol supplements show that this reduces insulin resistance and ameliorates glucose intake [19]. When diabetic patients were given 600 or 1200 mg alpha-tocopherol a day for a period of 2 months, it was seen that glycated hemoglobin and other proteins were clearly decreased [20]. In our study; alpha-tocopherol that is thought to reduce the tissue concentration, depending on the oxidative stress was given and the fact that this can generate positive results on vascular disorders has been emphasized. The protective effects of antioxidants are presented by experimental, clinical and epidemiological studies and it is thought that antioxidants can help in the treatment of diabetes and its complications. [21.22]. When 2000 IU of alpha-tocopherol per kg for 8 weeks was given to rats that got diabetes by Streptozotocin (STZ), it has been reported that they provided significant protection in DM-induced cardiac disorders. In another rat study, protective effects against oxidative stress and inflammation were seen when C, E and D were given after diabetes was formed by giving STZ [23]. Both vitamin E deficiency and oxidative condition were found to be associated with prediabetes in healthy looking rats [24]. In our study; alpha-tocopherol has been ensured to evaluate the positive morphological changes in the cardiovascular system of diabetic rats, especially in the arteries. Intracytoplasmic edema and swelling of smooth muscle cells in diabetic rat artery media layer, as well as pyknotic nuclei, elastic lamina degeneration, endothelial damage, presence of lipofuscin granules in the intima and media layer are important for showing the tissue damage of diabetes. (Fig.1C). It has been detected that tissue damage is fairly decreased and artery walls have features similar to the control group in Alpha-tocopherol given DM group (Fig.1A-1D)This morphological difference observed has been construed as a favorable effect of alpha tocopherol on tissue. also vessel diameter, lumen cap, vein The fact that there was no significant difference between DM and DM + alphatocopherol groups in terms of wall thickness and Tunica media thickness, but a significant difference in luminal diameter between Control and DM + alpha-tocopherol groups strengthened the idea that the beneficial effect of alpha tocopherol was related to dosage and duration (p <0,005). In maintaining the structural and functional properties of the vascular wall; smooth muscle cells and integrity of endothelial cells have been observed to play a critical role (Fig.1)

To the best of our knowledge, similar studies have not been found in the literature to compare the results of this study.

Meanwhile, in the literature alpha tocopherol studies that contradict the positive results are also mentioned. Evaluating the role of antioxidant micronutrients in cardiovascular events or development in DM patients In Sarmento et al. (2013), reported high and inadequate quality of information due to high clinical heterogeneity among studies [25]. In addition, it has been suggested in some clinical studies that antioxidant supplementation (vitamin C, alpha-tocopherolve β carotene) does not provide a significant benefit in preventing cardiovascular events and may even cause mortality. [7,26]. Cai et al. also emphasized that vascular pathology is not responsible for primary cardiomyopathy. In this study, the role of micro-nutrients such as alpha-tocopherol as an antioxidant in the presence or development of cardiovascular events in diabetic patients was evaluated. However, it has ben observed that the results of the studies include high clinical heterogeneity.

Conclusion

In conclusion; in our study, as a result of histological examination of vascular structure in rats with diabetes, the use of alpha-tocopherol is thought to have an effect on the antioxidant system and may have a positive effect on vascular wall damage. However, it has ben surmised that the healing effect of alpha-tocopherol on cellular damage depending on the complications that occur in vascular structure, is limited. And it has been concluded that the dose-dependent efficacy should be evaluated by further investigation.

Acknowledgements

I would like to thank Prof. Dr. Nehir Sucu who contributed greatly to the achievement of the study data at every stage of our study. Also I would like to thank Asist. Prof. Dr. Hüseyin Selvi who made statistical analysis of the work.

Conflict of Interest: Authors have none conflict of interest declared within the manuscript.

References

- 1. Satman I. TURDEP-II Sonuçları. Türk Endokronoloji ve Metabolizma Derneği [homepage on the internet] ;Avaible from: http://www.turkendokrin.org/file / TURDEP II 2011.
- 2. Joydeep Das, Vandana Vasan, Parames C.Sil. Taurine exerts hypoglycemic effect in alloxan-induced diabetic rats, improves insulin-mediated glucose transport signaling pathway in heart and ameliorates cardiac oxidative stress and apoptosis, Toxicology and Applied Pharmocology 2012; 258:296–308.
- **3.** Keskin Ö, Balcı B. Diabetes Mellitus ve Kardiyovasküler Komplikasyonlar, Kafkas J Med Sci 2011; 1(2): 81–85.
- **4.** Zakaria EM, Bassossy HE El-Maraghy NN, Ahmed A,AliAA. PARP-1 inhibition alleviates diabetic cardiac

complications in experimental animals. European Journal of Pharmacology 2016; 791: 444–54.

- Oliveira, R.J., deOliveira, V.N., Deconte, S.R., Calabria, L.K., d aSilvaMoraes, A., Espindola, F.S., 2014. Phaseolamin treatment prevents oxidative stress and collagen deposition in the hearts of streptozotocin-induced diabetic rats. Diab. Vasc. Dis. Res 11(2): 110–17.
- **6.** Altan N, Sepici Dinçel A, Koca C. Diabetes Mellitus ve Oksidatif Stres. Türk Biyokimya Dergisi [Turkish Journal of Biochemistry Turk J Biochem] 2006; 31 (2): 51–56.
- 7. Hamamcıoğlu AC. Diyabette Oksidatif Stres ve Antioksidanların Rolü. Türk Diyab Obez / Turk J Diab Obes / 2017; 1: 7-13.
- 8. Özkan Y, Yilmaz O, Ozturk AI, Erşan Y. Effects of triple antioxidant combination (vitamin E, vitamin C and alphalipoic acid) with insulin on lipid and cholesterol levels and fatty acid composition of brain tissue in experimental diabetic and non-diabetic rats, Cell Biol Int 2005; 29(9): 754–60.
- 9. Sen CK, Khanna S, Roy S. Tocotrienols: Vitamin E beyond tocopherols, Life Sciences 2006; 78: 2088-98.
- **10.** Manning PJ, Sutherland WHF, Walker RJ, Williams SM, Jong SA, Ryalls AR, Berry EA. Effect of highdose vitamin E on insulin resistance and associated parameters in overweight subject. Diabetes Care 2004; 27: 2166-71.
- **11.** <u>Jilani T</u>, <u>Iqbal MP</u>. Vitamin E deficiency in South Asian population and the therapeutic use of alpha-tocopherol (Vitamin E) for correction of anemia, <u>Pak J Med Sci</u> 2018 Nov-Dec; 34(6): 1571-75.
- 12. Yenigün M. Her Yönüyle Diabetes Mellitus. Nobel Tıp Kitabevi 2001 (2.Baskı); 15: 237-43.
- **13.** Ceriello A, Ihnat MA, Thorpe JE. The 'metabolic memory': is more than just tight glucose control necessary to prevent diabetic complications? J Clin Endocrinol Metab 2009; 94: 410–15.
- **14.** Ceriello A. Hyperglycaemia and the vessel wall: the pathophysiological aspects on the atherosclerotic burden in patients with diabetes European Journal of Cardiovascular Prevention and Rehabilitation 2010; Vol 17 (Suppl 1).
- **15.** Esper RJ, Nordaby RA, Vilarino JO, Paragano A, Cacharro'n JL, Machado RA. Endothelial dysfunction: a comprehensive appraisal, Cardiovasc Diabetol 2006; 5: 4.
- 16. Bahçeci S, Canoruç N, Nergiz Y, Söker S, Gökalp D, Akbalık ME, Tutşi Y. Alloksan İle Oluşturulan Deneysel

Diyabetin Kardiyo-Vasküler Sistem Üzerindeki Akut Etkilerinin Işık Mikroskobik Düzeyde İncelenmesi. Dicle Tıp Dergisi 2007; 34(2): 111-15.

- **17.** Seghieri G, Di Simplicio P, Anichini R, Alviggi L, De Bellis A, Bennardini F, Franconi F. Platelet antioxidant enzymes in insulin-dependent diabetes mellitus, Clin Chim Acta 2001; 309(1): 19-23.
- Haskins K, Bradley B, Powers K, Fadok V, Flores S, Ling X, Pugazhenthi S, Reusch J, Kench J. Oxidative stress in type 1 diabetes. Ann N Y Acad Sci 2003; 1005: 43–54.
- Paolisso G, D'Amore A, Giugliano D, Ceriello A, Varricchio M, D'Onofrio F. Pharmacologic doses of vitamin E improve insulin action in healthy subjects and non-insulin-dependent diabetic patients. Am J Clin Nutr. 1993; 57(5): 650-56.
- **20.** Ceriello A, Giugliano D, Quatraro A, Dello Russo P, Lefèbvre PJ. Metabolic control may influence the increased superoxide generation in diabetic serum, Diabet Med 1991; 8(6): 540–42.
- **21.** Johansen JS, Harris AK, Rychly DJ, Ergul A. Oxidative stress and the use of antioxidants in diabetes: linking basic science to clinical practice, Cardiovasc Diabetol 2005; 4: 5.
- **22.** Hamblin M, Smith HM, Hill MF. Dietary supplementation with vitamin E ameliorates cardiac failure in type 1 diabetic cardiomyopathy by suppressing myocardial generation of 8-isoprostaglandin F2 alpha and oxidized glutathione. J Card Fail. 2007; 13(10): 884–92.
- **23.** Greń A. Effects of vitamin E, C and D supplementation on inflammation and oxidative stress in streptozotocin-induced diabetic mice, Int J Vitam Nutr Res 2013; 83(3): 168-75.
- 24. Rodríguez-Ramírez G, Simental-Mendía LE, Carrera-Gracia MA, Quintanar-Escorza MA. , Arch Med Res 2017; 48(3): 257-62.
- **25.** Sarmento RA, Silva FM, Sbruzzi G, Schaan BA, Almeida JC. Antioxidant Micronutrients and Cardiovascular Risk in Patients with Diabetes: A Systematic Review. Arq Bras Cardiol. 2013;101(3): 240-8.
- **26.** Vivekananthan DP, Penn MS, Sapp SK, Hsu A, Topol EJ. Use of antioxidant vitamins for the prevention of cardiovascular disease: meta-analysis of randomised trials, Lancet 2003; 361(9374): 2017–23.

Cite this article: Leyla Bahar, Mehmet Gül. Histological investigation of the effect of A-Tocopherol on Arterial Wall Structure in Diabetic Rat Model. Indian J. Pharm. Biol. Res.2018; 6(4):5-9.

All © 2018 are reserved by Indian Journal of Pharmaceutical and Biological Research

This Journal is licensed under a Creative Commons Attribution-Non Commercial -Share Alike 3.0 Unported License. This article can be downloaded to ANDROID OS based mobile.